



#### **OPEN ACCESS**

#### Edited by:

Aikaterini Patsatsi, Aristotle University of Thessaloniki, Greece

#### Reviewed by:

Thilo Gambichler, University Hospital of the Ruhr, Germany Irina Khamaganova, Pirogov Russian National Research Medical University, Russia

#### \*Correspondence:

Azadeh Goodarzi azadeh\_goodarzi1984@yahoo.com; goodarzi.a@iums.ac.ir

<sup>†</sup>These authors have contributed equally to this work and share first authorship

# ‡ORCID:

Zahra Lotfi
orcid.org/0000-0003-4603-644X
Anousheh Haghighi
orcid.org/0000-0001-8575-8838
Amirhossein Akbarzadehpasha
orcid.org/0000-0001-9700-9359
Samaneh Mozafarpoor
orcid.org/0000-0001-9417-4295
Azadeh Goodarzi
orcid.org/0000-0002-1249-4429

## Specialty section:

This article was submitted to Dermatology, a section of the journal Frontiers in Medicine

Received: 21 June 2021 Accepted: 14 September 2021 Published: 20 October 2021

## Citation:

Lotfi Z, Haghighi A,
Akbarzadehpasha A, Mozafarpoor S
and Goodarzi A (2021) Pansclerotic
Morphea Following COVID-19: A
Case Report and Review of Literature
on Rheumatologic and
Non-rheumatologic Dermatologic
Immune-Mediated Disorders Induced
by SARS-CoV-2.
Front. Med. 8:728411.
doi: 10.3389/fmed.2021.728411

# Pansclerotic Morphea Following COVID-19: A Case Report and Review of Literature on Rheumatologic and Non-rheumatologic Dermatologic Immune-Mediated Disorders Induced by SARS-CoV-2

Zahra Lotfi <sup>1,2†‡</sup>, Anousheh Haghighi <sup>3†‡</sup>, Amirhossein Akbarzadehpasha <sup>4‡</sup>, Samaneh Mozafarpoor <sup>5‡</sup> and Azadeh Goodarzi <sup>2\*‡</sup>

<sup>1</sup> Department of Dermatology, Faghihi Hospital, Shiraz University of Medical Sciences, Shiraz, Iran, <sup>2</sup> Department of Dermatology, Rasool Akram Medical Complex, Iran University of Medical Sciences, Tehran, Iran, <sup>3</sup> Department of Rheumatology, Rasool Akram Medical Complex, Iran University of Medical Sciences, Tehran, Iran, <sup>4</sup> Department of Internal Medicine, Rasool Akram Medical Complex, Iran University of Medical Sciences, Tehran, Iran, <sup>5</sup> Department of Dermatology, Skin Diseases and Leishmaniasis Research Center, Isfahan University of Medical Sciences, Isfahan, Iran

While mucocutaneous manifestations of COVID-19 have been frequently reported and added to our knowledge every day during the pandemic, another issue is the COVID-related diseases that can present as intensified lesions of underlying diseases, a new disease, or changes in the behavior of an old lesion. Given that immune system overreaction and cytokine storm are among the most prominent events in COVID-19, the incidence of autoimmune diseases is expected to increase after COVID-19, as confirmed in several reports. To increase the body of knowledge about short- and long-term outcomes of COVID-19 for specialists, it is essential that similar cases be reported and collected for years to come. The present study investigated a case of pansclerotic morphea that rapidly progressed a few weeks after infection with COVID-19 in a 57-year-old woman with no history of any autoimmune skin or rheumatic diseases. She was prescribed outpatient COVID-19 treatment of azithromycin, vitamins D and C, and then quarantined for 2 weeks. The manifestations of the disease were exacerbated at each follow-up and sampling visit at short intervals. This kind of pansclerotic morphea is reported for the first time.

Keywords: skin disorder, morphea, generalized morphea, dermatology, pansclerotic morphea

1

## **KEY POINT**

COVID-19-induced autoimmune skin diseases have already been reported. Through reporting a new case of such diseases and a review of the literature, the current article attempts to facilitate the diagnosis of new cases of COVID-induced autoimmune diseases that may occur in the coming years after the pandemic has been contained.

# INTRODUCTION

The outbreak of the new SARS-CoV-2 has rapidly spread and infected many people throughout the world since early 2020 (1). Meanwhile, the complications brought by the virus have concerned many people. Given that viruses trigger immune responses, it is predictable that viral diseases cause autoimmune diseases through the viral attack itself or the immune dysregulation due to inflammatory responses. The skin is one of the most important organs that manifest the symptoms and complications of COVID-19 through various types of lesions including exanthematous rashes, urticarial rashes, and mucosal lesions. Since many chronic skin diseases are mediated by immune responses, specialists are in dire need of knowledge about COVIDinduced skin diseases. To date, a number of such lesions have been investigated and reported in published articles (2, 3).

The effect of COVID-19 on autoimmune skin diseases can appear as exacerbation of a pre-existing disease (4), changes in manifestations of the disease (5), or causing the disease for the first time. It is worth noting that some of these diseases are exacerbated because patients discontinue immunomodulatory medications, which have been discussed in detail in published guidelines (6).

This is the first case report of pansclerotic morphea (PSM) following COVID-19. In this study, a new case of pansclerotic morphea following COVID-19 infection in a 57-year-old previously healthy woman was studied. After her first symptoms of malaise and stiffness of skin and myalgia, an internal medicine referred her to the rheumatologist. Then a dermatology consult was demanded after some lab tests showing high amounts of ANA and Anti-ds DNA and CRPa. Manifestations of generalized skin stiffness were noted, especially on shins, arms, and abdomen, wherein some areas had the peau d'orange feature. Afterward, a deep biopsy of the skin for further investigations was performed which resulted in sclerodermoid changes. According to clinical examination, the final diagnosis was post-COVID PSM.

# **CASE REPORT**

A 57-year-old woman with no underlying diseases attended our internal disease clinic on October 15, 2020, presenting with respiratory symptoms, general weakness, and myalgia. Once her PCR test for SARS-CoV-2 was reported positive, she was prescribed outpatient COVID-19 treatment of azithromycin, vitamins D and C, and quarantined for 2 weeks. A retest of that patient on October 28, 2020, was negative, so she resumed her daily functions. During recovery, symptoms of weakness and myalgia persisted, to which arthralgia and arthritis of the ankles and knees were added. Furthermore, difficulty in performing knee flexion impaired the daily functions of the patient. The examinations carried out by the internist ruled out deep vein thrombosis (DVT), hemostasis problems, and heart failure. The lab tests showed high platelet count and ESR, so the physician ordered a complete rheumatology

panel. The test results revealed higher than normal ranges for Antinuclear Antibody (ANA), anti-double stranded (anti-ds) DNA, Angiotensin-Converting Enzyme (ACE), and C-reactive protein (CRP). At this stage, the patient was referred to a rheumatologist for further investigations regarding suspected collagen-vascular diseases.

The rheumatologist ordered the tests again, which revealed ACE to be higher than the normal range while ANA and antids DNA were negative. Physical examination revealed taut skin and subcutaneous tissue of the left upper limb, in addition to arthritis and arthralgia, so the patient was referred to the dermatology department for a scleroderma work-up. Changes in favor of scleroderma morphea were observed in the first visit of the patient to the dermatology clinic. Physical examination revealed the skin had turned shiny and tight (Figure 1). When touched, the skin felt rather sclerotic and lost the ability to fold compared with normal skin. Severe sclerosis was observed in both pretibial regions. In addition to changes in the arm and lower abdomen in favor of morphea, clinically deep morphea could not be differentiated from eosinophilic fasciitis. Therefore, a deep biopsy was performed on the left pre-tibial and left arm regions which showed changes in favor of sclerodermoid changes and no sign of eosinophilic fasciitis (Figure 2). Reexamination 2 weeks later revealed the exacerbation of previous lesions, newly formed lesions that rapidly spread to the proximal lower limbs and distal upper limbs, and difficult and painful movement of the limb. The pathology report corresponded to scleroderma/morphea in both regions. Treatment initiated with corticosteroids and the patient underwent further examinations while the case report was being written. The timeline of events can be seen in **Figure 3**.

Given the high levels of CRP and ACE in the lab tests, a CT scan on the lungs was carried out. The CT scan showed a mass in the upper lobe of the right lung, so the patient underwent a needle biopsy, which led to the diagnosis of lung adenocarcinoma. Next, a PET-scan of the lung was performed to assess staging of the adenocarcinoma, and the patient underwent lobectomy of the right lung. Given the patient's underlying conditions, the systemic treatment for morphea was postponed and the patient received only topical medications until the results of the lung cancer assessment were ready. At this stage, the lesions of the patients had stabilized and tissue pain and tenderness reduced. Afterward, lung lobectomy surgery was performed, and the tumor was excised completely. During the follow ups, there were no signs of tumor recurrence. Considering her condition, we preferred to treat her skin condition with topical therapy with corticosteroids and emollients. Then, the patient declared an improvement in pain and stiffness of the skin.

Given the onset of these lesions and their rapid spread immediately after infection with COVID-19, the imbalance of immunomodulatory factors and the activation of the autoimmune response to the virus were considered to have triggered this rapid spread. Lung cancer was accidentally found during the follow-up. Although morphea has been reported as a paraneoplastic syndrome in various types of cancer such as lung small cell carcinoma or breast carcinoma (7–9), it has not been

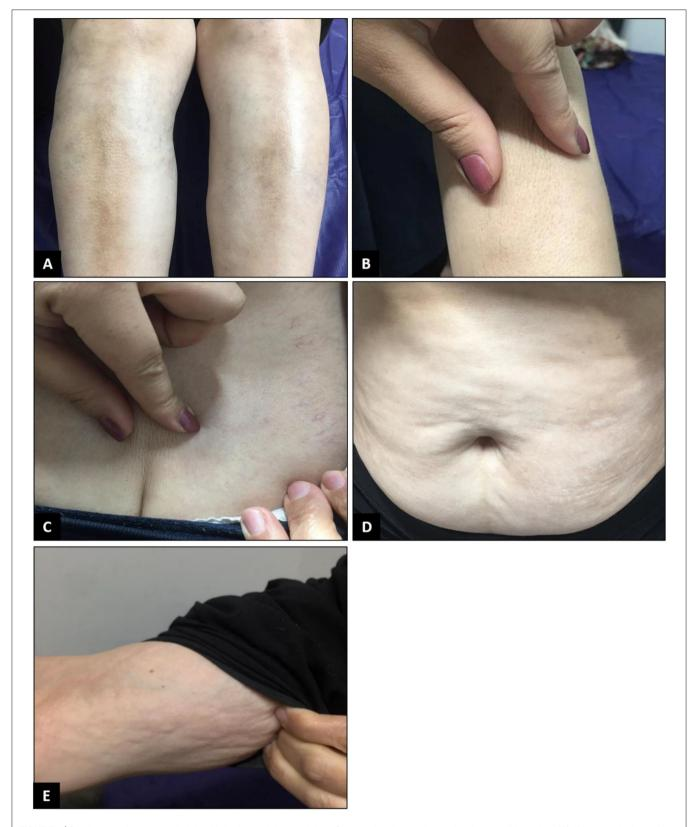

FIGURE 1 | Physical examination revealed the skin had turned shiny and tight. Severe sclerosis was detected on both pretibial regions (A). When touched, the skin felt rather sclerotic and lost the ability to fold compared to normal skin (B,C). Changes in the arm and lower abdomen in favor of morphea were also observed (D,E).

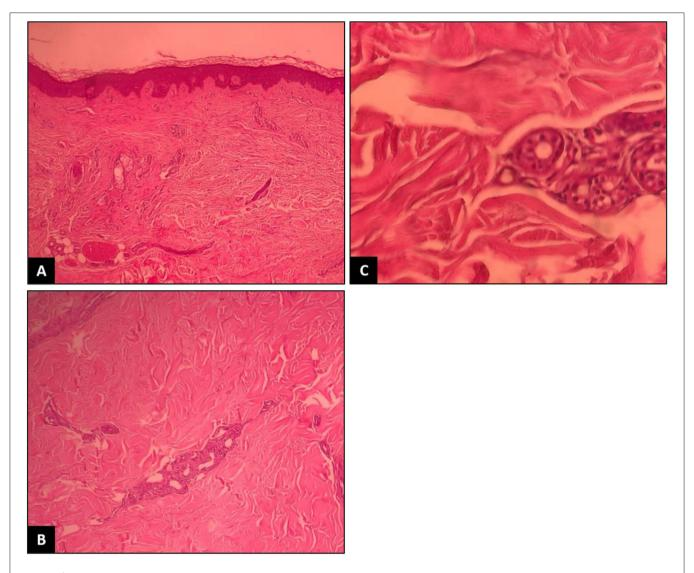

FIGURE 2 | Thickening and hyalinization of connective tissue of deep dermis, subcutaneous fat and muscular fascia, and mucin deposition (A). Atrophy of adnexal structures, increased fibroblastsand dense collagens through the deep dermis (B). Infiltrative changes in the eccrine glands (C). No obvious eosinophilic infiltration was detected.

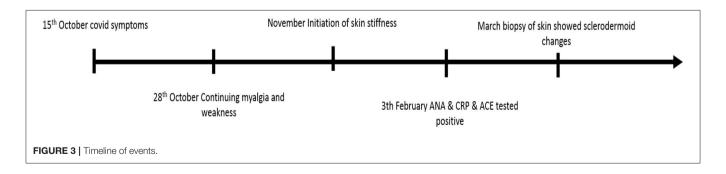

reported as a paraneoplastic phenomenon after adenocarcinoma of the lung. Therefore, its occurrence in this patient can be more attributed to COVID-19 complications. This is the first report of this type of PSM after COVID-19 infection.

# **DISCUSSION AND CONCLUSION**

Morphea, also known as localized scleroderma, is a chronic autoimmune disease identified by skin inflammation and

TABLE 1 | Categories of different types of morphea.

Morphea subtype  Circumscribed		Туре	Clinical manifestation  One or more round/oval lesions Histopathological changes limited to the dermis		
		Superficial			
		Deep	One or more round/oval lesions Histopathological changes involve dermis, subcutaneous tissue, fascia, or muscle		
Linear		Trunk/limb	Linear lesions Probably from subcutaneous tissue without the involvement of the dermis May involve muscle or bone		
		Head	Progressive hemifacial atrophy (PHA); En coup de saber (ECDS); linear lesions on the face and scalp (with possible involvement of the underlying bone)		
Generalized	Coalescent plaque		≥ 4 plaques in at least 2 of the 7 anatomical sites (Head and neck, right/left upper limbs, right/left lower limbs, anterior/posterior trunk) Uniform pattern: interconnected inflammatory plaques in the folds, pelvic girdle, lower abdomen, and proximal thighs. Symmetrical pattern: Peripheral symmetrical plaques around the breast, umbilicus, arm, and legs		
	Pansclerotic		Peripheral involvement of large parts of the body surface (without involving the tips of the fingers and toes), including skin, subcutaneous tissue, muscle, and bone.  No involvement of internal organs, which is characteristic of scleroderma		
Mixed			A mixture of any of the above subtypes (for example: linear—circumscribed)		

TABLE 2 | COVID-19-induced collagen-vascular diseases.

Researchers	Treatment measures	Tests	Skin lesions	Patient	Row
			Timing of lesions	Disease	
Slimani et al. (30)	Inpatient treatment for COVID-19	Thrombocytopenia	Papular lesions	23-year-old woman	1
	Single-dose hydroxychloroquine	Lymphopenia ↑ PT ↑ D-Dimer			
	Methylprednisolone	↑ PTT  ANA  Anti-dsDNA  Anticardiolipin  Anti-β₂ Glycoprotein  Lupus Anticoagulant  ↓ Complement  Positive direct coombs test  Proteinuria			
	No treatment for skin lesions	rotonuna	13 days after the diagnosis of SARS-COV-2	Systemic lupus erythematosus	
'amani et al.	Outpatient treatment of COVID-19	Leukopenia Thrombocytopenia	Urticaria	43-year-old man	2
(31)	Hydroxychloroquine	↑ CRP  ↑ LDH  ↑ Troponin  Anti-Ro  Anti-La  Anti-CCP  Anti-dsDNA			
	Treatment for skin lesions		4 weeks after the diagnosis of SARS-COV-2	Systemic lupus erythematosus	
	Methylprednisolone pulse				
	Hydroxychloroquine —————————————————————Prednisolone				
	Cyclophosphamide pulse				

(Continued)

# TABLE 2 | Continued

Researchers	Treatment measures	Tests	Skin lesions Timing of lesions	Patient Disease	Row
Bonometti et al. (32)	Treatment for skin lesion	Thrombocytopenia ANA	Edema, fingertips, and lower limb	85-year-old woman	3
	Single-dose hydroxychloroquine	Hematuria	cyanosis (Vasculitis of		
	Methylprednisolone		fingertips)		
			-	Systemic lupus erythematosus	
Severino et al. (33)	Treatment for skin lesion –		White sclerotic lesions with red	62-year-old woman	4
	Topical clobetasol	•	halo (lilac ring) on the trunk	WOITIAIT	
			While recovering from SARS-COV-2	Morphea	

# TABLE 3 | Other COVID-19-induced skin diseases.

Researchers	Treatment measures	Tests	Ski lesions	Patient	Row
			Timing of lesions	Disease	
Capalbo et al. (34)	Diagnosis was confirmed by trichoscopy	-	Some alopecia patches in the beard area	38-year-old man	1
			A month after infection with SARS-COV-2	Alopecia areata	
Rossi et al. (35)	Diagnosis was confirmed by trichoscopy Treatment for skin lesions	-	Progressive hair loss with a patchy pattern in the vertex and parietal regions	29-year-old woman	2
	Triamcinolone Acetonide Topical steroids Bimatoprost Vitamin D Probiotics		regions		
			A month after infection with SARS-COV-2	Alopecia areata	
Sgubbi et al. (36)	Outpatient treatment for COVID-19	-	Hair loss with a patchy pattern in the temporoparietal	54-year-old woman	3
00)	Hydroxychloroquine		tomporopariotal	Woman	
	Diagnosis was confirmed by dermatoscopy Treatment for skin lesions		Two months after infection with SARS-COV-2	Alopecia areata	
	Topical Clobetasol				
Fivenson et al. (37)	-	-	Rapidly progressive hair loss causing loss of total body hair	56-year-old woman	4
			Two months after infection with SARS-COV-2	Alopecia areata	
Mathieu et al. (38)	Diagnosis of psoriasis was confirmed by punch biopsy	-	Blisters on the palms of the hands spreading to the forearms, trunk, and scalp	62-year-old woman	5
			Two weeks after the diagnosis of SARS-COV-2	Pustular psoriasis	
Dadras et al. (39)	Inpatient treatment for COVID-19	-	Extensive patch and pustular erythematous	60-year-old man	6
	Methylprednisolone pulse				
	Treatment for skin lesions		26 days after diagnosis of SARS-COV-2	Spreading pustular psoriasis	
	Prednisolone tapering			F-201.0000	

sclerosis. Scleroderma and morphea are diagnosed with skin sclerosis and have common pathological manifestations. Both diseases present with dermal and subcutaneous sclerosis and no fibroblast proliferation. However, morphea is different from scleroderma in demographic and clinical terms. Unlike scleroderma, involvement of the internal organs is uncommon and the mortality rate is lower in morphea. Different types of morphea are shown in **Table 1** (10).

The generalized morphea is identified by more than four plaques of at least 3 cm that involve two or more anatomical regions. This type of morphea is differentiated from scleroderma by the absence of Raynaud's, sclerodactyly, no facial involvement, no nail fold involvement in capillaroscopy, no visceral involvement, and no specific autoantibodies. Although systemic sclerosis has been reported as a paraneoplastic phenomenon, the association of morphea with cancer has not been demonstrated (11).

Pansclerotic morphea is a type of severe and progressive generalized morphea that deeply spreads into the subcutaneous tissue and invades the muscles, tendons, and bones. The lesions normally appear on the extensor side of the four limbs and trunk, and gradually affect the entire body surface, including the head and neck, causing joint stiffness, deformity, ulceration, and calcification. Squamous cell carcinoma has been reported on the skin lesions of this kind of morphea (12). Disabling PSM of childhood (DPMC) is a rare subtype of juvenile localized scleroderma (JLS) characterized by pansclerosis mainly affecting children under the age of 14. This aggressive disease has a poor prognosis due to the rapid progression of deep musculoskeletal atrophy resulting in cutaneous ulceration and severe joint contractures (13).

Given the stiffness and swelling of the knee in the patient, the above-discussed case was considered to be of PSM type.

There has been much concern about the effect of COVID-19 on the incidence or exacerbation of autoimmune diseases since the outbreak of SARS-CoV-2. Numerous papers have been published about the effects of COVID-19 on the exacerbation of autoimmune diseases. The experience of COVID-19 in people with underlying skin diseases, such as psoriasis, lupus, and rheumatoid arthritis, was documented over time and led to recommendations for modifying the administration of immunomodulatory medications during the pandemic. However, the new cases of these diseases following infection with SARS-CoV-2 when the initial symptoms of COVID-19 abate. Given the high burden of collagenvascular and chronic skin diseases on the life of the patient, we decided to gather and review articles investigating the incidence of new skin diseases reported after COVID-19 to draw the attention of specialists to this important issue (Tables 2, 3). COVID-induced collagen-vascular diseases are presented in Table 2, and other COVID-induced skin diseases in Table 3. It should be noted that COVID-19 vaccination might have some similar effects on immune system responses and cause autoimmune diseases, as there have been some reports to date (14, 15). Therefore, similar reviews of literature and more investigations on that topic are recommended.

It is recommended that reports of new cases of skin diseases be gathered in review articles to help specialists in this field properly diagnose, treat, and manage such diseases.

During the pandemic, the authors especially focused on various skin manifestations of COVID-19 in their research on the subject (16–29).

# **LIMITATION AND STRENGTH**

Our study had a limitation. We did not long-term follow-up. Because of the pandemic, the authors decided to release the information to be available to researchers as soon as possible. Thus, the diagnosis of lung cancer in between may have affected the results. However, the importance of our study is that it reported a unique and new manifestation, which is the first case of a particular type of autoimmune disease following COVID-19.

# DATA AVAILABILITY STATEMENT

The original contributions presented in the study are included in the article/supplementary material, further inquiries can be directed to the corresponding author/s.

## **ETHICS STATEMENT**

Written informed consent was obtained from the patient for participation in the study and the rights of the subject were protected. To observe ethical principles, the names of the patients were not mentioned in the paper. Written informed consent was obtained from the patient for publication of this case report and any accompanying images.

#### **AUTHOR CONTRIBUTIONS**

All authors listed have made a substantial, direct and intellectual contribution to the work, and approved it for publication.

## **ACKNOWLEDGMENTS**

The authors would like to thank RasoolAkram Medical Complex Clinical Research Development Center (RCRDC) for its technical and editorial assistance.

# **REFERENCES**

- Wu Z, McGoogan JM. Characteristics of and important lessons from the coronavirus disease 2019 (COVID-19) outbreak in China: summary of a report of 72 314 cases from the Chinese Center for Disease Control and Prevention. JAMA. (2020) 323:1239–42. doi: 10.1001/jama.2020.2648
- Wollina U, Karadag AS, Rowland-Payne C, Chiriac A, Lotti T. Cutaneous signs in COVID-19 patients: a review. *Dermatol Ther.* (2020) 33:e13549. doi: 10.1111/dth.13549
- Seirafianpour F, Sodagar S, Pour Mohammad A, Panahi P, Mozafarpoor S, Almasi S, et al. Cutaneous manifestations and considerations in COVID-19 pandemic: a systematic review. *Dermatol Ther.* (2020) 33:e13986. doi: 10.1111/dth.13986
- Mohamadi M, Goodarzi A, Aryannejad A, Fattahi N, Alizadeh-Khoei M, Miri S, et al. Geriatric challenges in the new coronavirus disease-19 (COVID-19) pandemic: A systematic review. *Med J Islamic Repub Iran.* (2020) 34:123. doi: 10.34171/mjiri.34.123
- Ghalamkarpour F, Pourani MR, Abdollahimajd F, Zargari O. A case of severe psoriatic erythroderma with COVID-19. *J Dermatol Treat.* (2020) 4:1–3. doi: 10.1080/09546634.2020.1799918
- Nobari NN, Goodarzi A. Patients with specific skin disorders who are affected by COVID-19: what do experiences say about management strategies? A systematic review. *Dermatol Ther*. (2020) 33:e13867. doi: 10.1111/dth.13867
- Desmond BL, Blattner CM, Young J. Generalized morphea as the first sign of breast carcinoma: a case report. *Dermat Online J.* (2016) 22:13030/qt2tr4496q. doi: 10.5070/D3222030094
- Benekli M, Yalçin B, Güler N, Tekuzman G. Disseminated morphea in small cell lung cancer. Acta Derm Venereol. (1998) 78:71–2. doi: 10.1080/00015559850135931
- Kikuchi K, Hoashi T, Yazawa N, Tamaki K. Pseudoscleroderma associated with cancer. Clin Experi Dermatol. (2006) 31:381–3. doi: 10.1111/j.1365-2230.2006.02092.x
- Varga J, Denton CP, Wigley FM, Allanore Y, Kuwana M. Scleroderma: From Pathogenesis to Comprehensive Management. New York, NY: Springer (2016).
- García-Vázquez A, Guillen-Climent S, Quiles MR. RF-Generalized Morphea: Definition and Associations. Actas Dermosifiliogr. (2020) 112:366–7. doi: 10.1016/j.ad.2019.05.021
- Asano Y, Fujimoto M, Ishikawa O, Sato S, Jinnin M, Takehara K, et al. Diagnostic criteria, severity classification and guidelines of localized scleroderma. J Dermatol. (2018) 45:755–80. doi: 10.1111/1346-8138.14161
- Soh HJ, Samuel C, Heaton V, Renton WD, Cox A, Munro J. Challenges in the diagnosis and treatment of disabling pansclerotic morphea of childhood: case-based review. *Rheumatol Int.* (2019) 39:933–41. doi: 10.1007/s00296-019-04269-w
- Kreuter A, Burmann SN, Burkert B, Oellig F, Michalowitz AL. Transition of cutaneous into systemic lupus erythematosus following adenoviral vector based SARS-CoV-2 vaccination. *J Eur Acad Dermatol Venereol.* (2021) 10:17514. doi: 10.1111/jdv.17514
- Gambichler T, Scholl L, Dickel H, Ocker L, Stranzenbach R. Prompt onset of Rowell's syndrome following the first BNT162b2 SARS-CoV-2 vaccination. J Eur Acad Dermatol Venereol. (2021) 35:e415. doi: 10.1111/jdv.17225
- Seirafianpour F, Mozafarpoor S, Fattahi N, Sadeghzadeh-Bazargan A, Hanifiha M, Goodarzi A. Treatment of COVID-19 with pentoxifylline: Could it be a potential adjuvant therapy? *Dermatol Ther.* (2020) 33:e13733. doi: 10.1111/dth.13733
- Atefi N, Behrangi E, Mozafarpoor S, Seirafianpour F, Peighambari S, Goodarzi A. N-acetylcysteine and coronavirus disease 2019: May it work as a beneficial preventive and adjuvant therapy? A comprehensive review study. *J Res Med Sci.* (2020) 25:109. doi: 10.4103/jrms.JRMS\_777\_20
- Sadeghzadeh-Bazargan A, Behrangi E, Goodarzi A. Systemic retinoids in the COVID-19 era-are they helpful, safe, or harmful? A comprehensive systematized review. *Iran J Dermatol.* (2020) 23:9–12. doi: 10.22034/IJD.2020.114847
- Sadeghzadeh-Bazargan A, Behrangi E, Goodarzi A. Cytokine storm and probable role of immunoregulatory drugs in COVID-19: a comprehensive review. *Iran J Dermatol.* (2020) 23:13–8. doi: 10.22034/IJD.2020. 114848

- Najar Nobari N, Seirafianpour F, Mashayekhi F, Goodarzi A. A systematic review on treatment-related mucocutaneous reactions in COVID-19 patients. *Dermatol Ther.* (2021) 34:e14662. doi: 10.1111/dth.14662
- Goodarzi A. A comprehensive review on COVID-19 infection and comorbidities of various organs. Acta Med Iranica. (2021) 59:5396. 10.18502/acta.v59i1.5396
- Nobari NN, Montazer F, Seirafianpour F, Nikkhah F, Aryanian Z, Goodarzi A. Histopathologic changes and cellular events of organs systems in COVID-19. *J Cell Mol Anesth.* (2021) 6:81–8. doi: 10.22037/jcma.v6i1.32528
- Kooranifar S, Sadeghipour A, Riahi T, Goodarzi A, Tabrizi S, Davoody N. Histopathologic survey on lung necropsy specimens of 15 patients who died from COVID-19: A large study from Iran with a high rate of anthracosis. *Med J Islamic Repub Iran*. (2021) 35:481–90. doi: 10.47176/mjiri.35.63
- Najar Nobari N, Seirafianpour F, Dodangeh M, Sadeghzadeh-Bazargan A, Behrangi E, Mozafarpoor S et al. A systematic review of the histopathologic survey on skin biopsies in patients with Corona Virus Disease 2019 (COVID-19) who developed virus or drug-related mucocutaneous manifestations. *Exp Dermatol.* (2021) 30:1233–53. doi: 10.1111/exd.14384
- Sadeghzadeh-Bazargan A, Rezai M, Nobari NN, Mozafarpoor S, Goodarzi A. Skin manifestations as potential symptoms of diffuse vascular injury in critical COVID-19 patients. *J Cutan Pathol.* (2021) 48:1266–76. doi: 10.1111/cup.14059
- Kalantari S, Sadeghzadeh-Bazargan A, Ebrahimi S, Yassin Z, Faiz SHR, Kabir A, et al. The effect of influenza vaccine on severity of COVID-19 infection: An original study from Iran. Med J Islam Repub Iran. (2021) 35:114. doi: 10.47176/mjiri.35.114
- Riahi T, Sadeghzadeh-Bazargan A, Shokri S, Ahmadvand D, Hassanlouei B, BaghestaniA, et al. The effect of opium on severity of COVID-19 infection: An original study from Iran. Med J Islam Repub Iran. (2021) 35:115. doi: 10.47176/mjiri.35.115
- Tavakolpour S, Aryanian Z, Seirafianpour F, Dodangeh M, Etesami I, Daneshpazhooh M, et al. A systematic review on efficacy, safety, and treatment-durability of low-dose rituximab for the treatment of Pemphigus: special focus on COVID-19 pandemic concerns. *Immunopharmacol Immunotoxicol.* (2021) 20:1–12. doi: 10.1080/08923973.2021.1953063
- Mashayekhi F, Seirafianpour F, Pour MohammadA, GoodarziA. Severe and life-threatening COVID-19-related mucocutaneous eruptions: A systematic review. Int J Clin Pract. (2021) 19:e14720. doi: 10.1111/ijcp.14720
- Slimani Y, Abbassi R, El Fatoiki FZ, Barrou L, Chiheb S. Systemic lupus erythematosus and varicella-like rash following COVID-19 in a previously healthy patient. J Med Virol. (2021) 93:1184–7. doi: 10.1002/jmv.26513
- Zamani B, Taba SM, Shayestehpour M. Systemic lupus erythematosus manifestation following COVID-19: a case report. J Med Case Rep. (2021) 15:29. doi: 10.1186/s13256-020-02582-8
- Bonometti R, Sacchi MC, Stobbione P, Lauritano EC, Tamiazzo S, Marchegiani A, et al., The first case of systemic lupus erythematosus (SLE) triggered by COVID-19 infection. Eur Rev Med Pharmacol Sci. (2020) 24:9695–7. doi: 10.26355/eurrev\_202009\_23060
- Severino P. Morphea (localized scleroderma) in a COVID-19 patient: a case report. J Clin Immunol Microbiol. (2021) 2:1–4. doi: 10.46889/JCIM.2021.2106
- Capalbo A, Giordano D, Gagliostro N, Balampanos CG, Persechino F, Orrù F, et al. Alopecia areata in a COVID-19 patient: A case report. *Dermatol Ther*. (2020) 34:e14685. doi: 10.1111/dth.14685
- 35. Rossi A, Magri F, Michelini S, Sernicola A, Muscianese M, Caro G, et al. New onset of alopecia areata in a patient with SARS-COV-2 infection: Possible pathogenetic correlations? *J Cosmet Dermatol.* (2021) 20:2004–5. doi: 10.1111/jocd.14080
- Sgubbi P, Savoia F, Calderoni O, Longo R, Stinchi C, Tabanelli M. Alopecia areata in a patient with SARS-Cov-2 infection. *Dermatol Ther.* (2020) 33:e14295. doi: 10.1111/dth.14295
- FIvenson D. COVID-19: association with rapidly progressive forms of alopecia areata. *Int J Dermatol*. (2021) 60:127. doi: 10.1111/ijd. 15317
- Mathieu RJ, Cobb CB, Telang GH, Firoz EF. New-onset pustular psoriasis in the setting of severe acute respiratory syndrome coronavirus 2 infection causing coronavirus disease 2019. JAAD Case Rep. (2020) 6:1360-2. doi: 10.1016/j.jdcr.2020.10.013

 Dadras MS, Diab R, Ahadi M, Abdollahimajd F. Generalized pustular psoriasis following COVID-19. Dermatol Ther. (2020) 34:e14595. doi: 10.1111/dth.14595

**Conflict of Interest:** The authors declare that the research was conducted in the absence of any commercial or financial relationships that could be construed as a potential conflict of interest.

**Publisher's Note:** All claims expressed in this article are solely those of the authors and do not necessarily represent those of their affiliated organizations, or those of

the publisher, the editors and the reviewers. Any product that may be evaluated in this article, or claim that may be made by its manufacturer, is not guaranteed or endorsed by the publisher.

Copyright © 2021 Lotfi, Haghighi, Akbarzadehpasha, Mozafarpoor and Goodarzi. This is an open-access article distributed under the terms of the Creative Commons Attribution License (CC BY). The use, distribution or reproduction in other forums is permitted, provided the original author(s) and the copyright owner(s) are credited and that the original publication in this journal is cited, in accordance with accepted academic practice. No use, distribution or reproduction is permitted which does not comply with these terms.